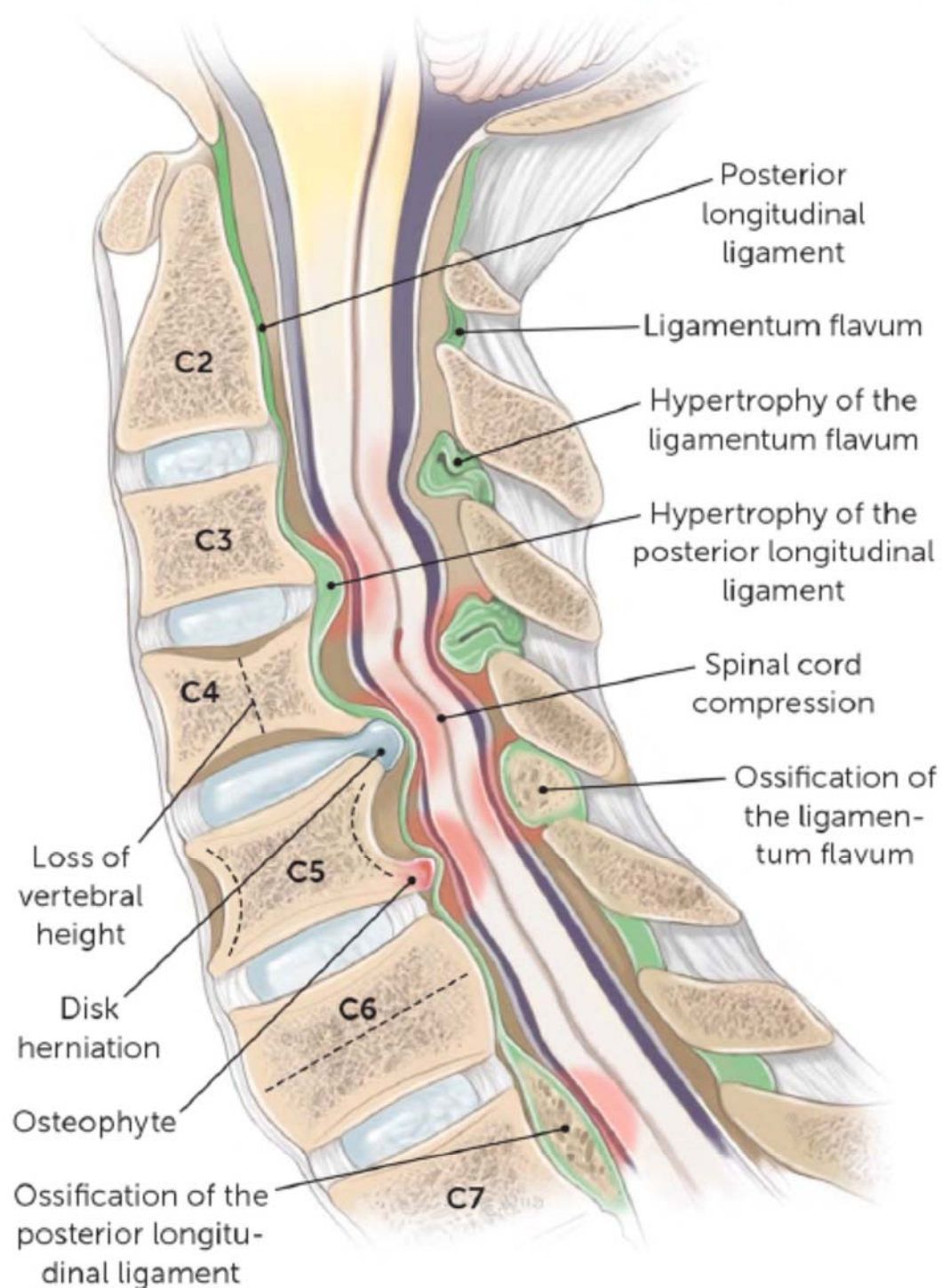




Sagittal view of the spinal cord demonstrating pathology that leads to degenerative cervical myelopathy.

Illustration by Catherine Delphia